Illicit drugs: What dermatologists need to know

Cara Hennings, MD, and Jami Miller, MD *Nashville, Tennessee*

We review the most common systemic and cutaneous signs of heroin, cocaine, methamphetamine, Ecstasy, and marijuana use. We also provide an overview of the skin and soft-tissue infections frequently found in intravenous drug users and the effects of the adulterants added to the drugs. (J Am Acad Dermatol 2013;69:135-42.)

Key words: adulterants; cutaneous manifestations; cocaine; cutting agents; dermatology; ecstasy; heroin; illicit drugs; intravenous drug users; levamisole; levamisole-induced purpura; marijuana; methamphetamine; puffy hand syndrome; skin and soft tissue infections; skin popping; track marks.

t has been estimated that 8% of the population aged 12 years or older are current users of illicit drugs. Because drug abuse carries a societal stigma, patients may not immediately report their history of drug abuse to the physician. It is important for dermatologists to recognize cutaneous signs of drug abuse to properly treat the patient.

CUTANEOUS SIGNS OF DRUG ABUSETrack marks

Track marks are caused by intravenous (IV) drug injection and occur as a result of venous damage and thrombosis with subsequent scarring of the veins and pigmentation of the overlying skin (Figs 1 and 2). They are the result of repeated injections, blunt needles, and irritation from the drug or the adulterants. The most common site is the medial vein in the antecubital fossa of the nondominant arm.^{2,3} However, many people inject in unseen places such as the popliteal fossa, dorsal veins of the feet, and inguinal veins to avoid this stigmata. It is important to note that the lack of track marks does not preclude IV drug use.4 Interestingly, IV use of cocaine usually does not induce track marks because it typically does not contain sclerosing chemicals that are added to other drugs such as heroin.⁵

Skin popping

Drug users may inject the drugs intradermally or subcutaneously. This is done accidentally or when veins are sclerosed from previous use, but some users do prefer this method of delivery. Skin popping leaves irregular, leukodermic, atrophic, punched-out scars caused by irreversible tissue injury (Fig 3). Hypertrophic scars or keloids can develop over these areas.^{6,7}

Puffy hand syndrome

Puffy hand syndrome is also a sign of past or current drug addiction. It presents as nonpitting edema of the back of the hands and may spare the fingers.⁸ Quinine, which is an adulterant that is added to heroin, is thought to be the cause as it induces lymphatic damage.⁹⁻¹¹

Sooting tattoos

These are caused by cooking the drugs and flaming the needles with matches and then injecting the carbon and soot into the dermis.^{6,12} Many times users will cover these lesions with commercial tattoos to make them less noticeable.⁶

Tourniquet hyperpigmentation

This occurs when users apply whatever is available for tourniquets (eg, belts, shoelaces) too tightly and leave it on for too long causing inflammation and subsequent postinflammatory hyperpigmentation.⁷

SPECIFIC DRUGS

Cocaine (coke, C, snow, flake, blow)

Cocaine is a sympathomimetic that causes feelings of euphoria, increased confidence, and well-being,

From Vanderbilt Dermatology. Funding sources: None.

Conflicts of interest: None declared.

Reprint requests: Jami Miller, MD, Vanderbilt Dermatology, 719 Thompson Ln, Suite 26300, Nashville, TN 37204. E-mail: Jami. miller@vanderbilt.edu. Published online February 11, 2013. 0190-9622/\$36.00

© 2012 by the American Academy of Dermatology, Inc. http://dx.doi.org/10.1016/j.jaad.2012.12.968

and results in tachycardia, hypertension, altered mental status, and mydriasis. Cocaine is extracted in the form of a coca paste from the Erythroxylum coca plant. It is treated with numerous chemicals to purify it into a water-soluble powder that is close to 100% pure. However, by the time the user buys it, dealers have generally diluted it with inert or active

CAPSULE SUMMARY

abused drugs.

· This review should enable

therapeutic planning.

The use of illicit drugs has become a

show cutaneous manifestations.

Here we provide a comprehensive

major societal problem; many illicit drugs

or the adulterants used with them can

review of the major cutaneous signs of

illicit drug use for the most commonly

dermatologists to recognize those signs

and enable correct diagnosis and

substances that will be discussed later in this article. Cocaine sold on the streets is a fine, bitter-tasting, white crystalline powder that can be mixed with water and injected, inhaled (snorted), or ingested orally but cannot be smoked. 13,14

The free-base form, also called "crack," is a hard/brittle substance that is produced by neutralizing the cocaine hydrochloride with sodium bicarbonate (baking soda) or ammonia mixed with water. It causes similar symptoms to powdered co-

caine but is more intense and addictive. Smoking crack affects the system in seconds as opposed to snorting cocaine, which takes around 15 minutes. Crack cocaine can only be smoked and is much cheaper and more accessible; subsequently, the use of cocaine has increased dramatically over the vears. 14

There are many cutaneous signs of cocaine abuse including halitosis, frequent lip smacking, cuts and burns on the lips from broken/chipped crack pipes, madarosis (loss of the lateral eyebrow) from the hot steam rising from the crack pipe, 5,15 palmar and digital hyperkeratosis from holding the hot crack, 16 and midline destructive lesions of the nasal septum caused by ischemia from snorting the cocaine. 5,17,18

"Snorter warts" are nasal verrucae that have been reported in cocaine abusers. They are caused by the transmission of the human papillomavirus on dollar bills. The dollar bills are used to snort the cocaine and are passed from one person to the next, which transmits the human papillomavirus infection. 19

Many types of vasculitis have been described in cocaine abusers such as urticarial vasculitis, 20 Churg-Strauss vasculitis, ²¹ necrotizing granulomatous vasculitis,²² palpable purpura, and Buerger disease.²³⁻²⁵ Pseudovasculitis with aggressive nasal destruction can be misdiagnosed as Wegener granulomatosis especially when the perinuclear antineutrophil cytoplasmic antibodies are falsely positive. 5,26 The cause is thought to be a combination of vascular ischemia because of the cocaine, irritation caused by the adulterants added to the cocaine, and infections secondary to trauma. 17

Adverse drug reactions have been reported in

caine use. The authors believed it was a result of an adulterant that was added to the cocaine, but it could not be confirmed.²⁸ Cocaine has also been reported to unmask or cause scleroderma.^{29,30}

Cocaine abuse can cause formication, which is a tactile hallucination of insects crawling underneath skin that leads to delusions of parasitosis and/or neurotic excoriations. 23,31

cocaine users. There is 1 case report of acute generalized exanthematous pustulosis,²⁷ and another report of a college student developing Stevens-Johnson syndrome twice because of co-

Heroin (smack, H, ska,

Heroin is an opiate that causes significant euphoria, addiction, respiratory depression, and miosis. It is synthesized from morphine, which is a naturally occurring substance extracted from the seed pod of the Asian opium poppy plant. The most common forms of heroin are a white powder or a black sticky substance called "black tar." 32 Heroin base (common in Europe) must be mixed with an acid such as lemon juice to dissolve in water. The hydrochloride salt (common in the United States) only requires water to dissolve. Heroin once dissolved is then heated, drawn into a syringe or eyedropper through cotton, and then injected. Historically, a bag of heroin had a purity of 1% to 10% but over the last 15 years, the purity has increased to an average of 40%. The higher purity has allowed the drug to be snorted and smoked, which has increased the appeal of heroin for many new users who are hesitant of injecting.¹⁴

There are many cutaneous signs of heroin abuse. Of addicts, 4% develop urticaria, which can last for days. They can develop a "high pruritus," which is intense itching especially on the genitals and face. There is a reported case of penile ulcers after injection into the dorsal vein of the penis³³ and necrotizing cellulitis of the scrotum after injection into the left femoral artery.³⁴ Pemphigus vegetans,³⁵ fixed drug eruptions, toxic epidermal necrolysis, necrolytic migratory erythema not associated with glucagonoma, and acanthosis nigricans have all been described with heroin abuse.

Abbreviations used:

IDUs: intravenous drug users

IV: intravenous

skin and soft-tissue infections SSTIs:

Methamphetamine (speed, meth, chalk, ice, crystal, crank, glass)

Methamphetamine causes euphoria, anxiety, increased energy, aggression, psychomotor agitation, hallucinations, and severe withdrawal. The availability of methamphetamine has increased over the years. It is made by the reduction of ephedrine or pseudoephedrine in "meth labs." It can now be made in a single 2-L bottle using batteries and fertilizer, which make meth labs more mobile. The process of making methamphetamine is very toxic and flammable. It may be injected, smoked, or snorted.³⁶

Signs of methamphetamine abuse are xerosis, pruritus, intense body odor, weight loss, premature aging, and hyperhidrosis. Users can develop a severe form of dental disease called meth mouth, which consists of rampant caries and enamel erosions starting at the gum line (Fig 4).³⁷ It is caused by a combination of xerostomia, bruxism (clenching and grinding of the teeth), and poor dental hygiene. Users may also develop formication leading to excessive skin picking especially on the face and premature aging. Acne excoriee and lichenoid drug eruptions³⁸ have been reported.

Cannabis (marijuana, pot, weed)

Cannabis use results in an altered mood and is made from the dried buds and flowers of the Cannabis sativa plant. The psychoactive chemical compound is delta-9-tetrahydrocannabinol.³⁹ The potency of marijuana has also increased over the years, and marijuana today can be 5 times stronger than the marijuana of the 1970s. 14 Marijuana is smoked as hand-rolled cigarettes (joints), pipes (bongs), or marijuana cigars (blunts). It can also be mixed with other drugs such as cocaine.

Chronic cannabis abuse can lead to cannabis arteritis that presents as peripheral necrosis most often of the lower limbs. It is a subtype of thromboangiitis obliterans. It is thought to be caused by the vasoconstrictive effects of delta-9-tetrahydrocannabinol and/ or a contaminant, such as arsenic, which is known to cause thromboangiitis obliterans in cigarette smokers. 40 A retrospective analysis cited it as one of the most frequent causes of peripheral arterial disease in adults younger than 50 years. 41 It may present with Raynaud phenomenon and digital necrosis. Claudication may be the presenting sign before the

development of ulcers or gangrene. 42 Duplex ultrasound can differentiate between cannabis arteritis and atherosclerosis. Treatment is for the patient to stop cannabis use and start aspirin 81 mg daily. For severe cases, iloprost (0.5-2.0 ng/kg/min), a prostaglandin, can be given. Patients may have complete revascularization with treatment. 43 Cannabis arteritis should be included in the differential of all young adults with peripheral necrosis.

Ecstasy

Ecstasy use results in euphoria, feelings of intimacy, and enhancement of body sensation. It first became popular in the rave/club setting. The main ingredient of Ecstasy is 3,4-methylenedioxymetamphetamine, but other drugs, such as ephedrine and gammahydroxybutyrate, can also be mixed into the tablet. 44

There are few cutaneous side effects of Ecstasy reported in the literature. An acneiform eruption called "Ecstasy pimples" has been described. It consists of papules and pustules on the face without comedones similar to perioral dermatitis. Hepatotoxicity was associated with the eruption in 1 patient. 45 A case of guttate psoriasis has been reported that occurred 4 days after Ecstasy ingestion and was thought to be caused by a rise in noradrenaline secondary to 3,4methylenedioxymetamphetamine. 46

SKIN AND SOFT-TISSUE INFECTIONS

Skin and soft-tissue infections (SSTIs) are very common among IV drug users (IDUs) (Fig 5). In fact, SSTIs are the most common disease for which users are admitted to the hospital. 47,48

The increased risk of SSTIs in IDUs is a result of many risk factors. A case-control study found that the independent risk factors for developing SSTIs were skin popping, the use of nonsterile needles, speedball injections (mixture of heroin and cocaine), and booting (drawing back blood usually into a dirty syringe before injection). 49 In one study, it was found that skin popping had a 5-fold greater risk of infection when compared with IV injection. 50 SSTIs associated with skin popping are usually multilobulated, deeper, and have more extensive necrosis than those in non-IDUs.

There are many different pathogens responsible for SSTIs in IDUs. Most cases have negative blood cultures. 51,52 One pathogen is cultured in 50% of the cases whereas more than 1 is found in 33% to 50%. 48,52 Anaerobic bacterial infections also commonly cause infections in IDUs.⁵³

Staphylococcus aureus is the most frequently cultured organism in SSTIs, followed by streptococcal species and other oral/skin pathogens. 12,51 Oral pathogens, including Eikenella corrodens, cause

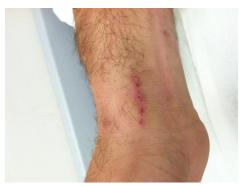

Fig 1. Track marks. Linear erythematous crusting in early lesions.

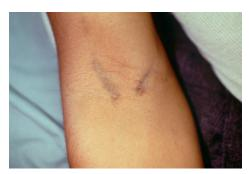

Fig 2. Track marks. Hyperpigmentation of overlying skin along course of vein. Image courtesy of Larry Stack, MD.

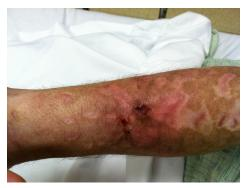

Fig 3. Skin popping scars. Multiple irregular, circular, hypopigmented scars on back of forearm. Central area of hemorrhagic crusting from recent injection.

infections because IDUs sometimes "clean" their needle or skin with their saliva before injection. 12,54,55 Drug dealers have been known to hide drug containers in their mouths during police raids, which was speculated to be the source of an outbreak of a clonal strain of Streptococcus pyogenes in Switzerland.⁵⁶

There have been numerous reports of SSTIs among IDUs as a result of uncommon pathogens, mainly caused by Clostridium species. Clostridium tetani and Clostridium botulinum are unusual

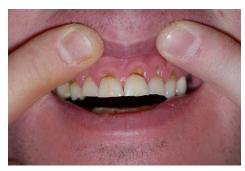

Fig 4. Meth mouth. Erosions of enamel starting at gum line. Image courtesy of R. Jason Thurman, MD, from Knoop et al, The Atlas of Emergency Medicine, Third Edition, (c) 2010, McGraw-Hill Education, New York, New York.

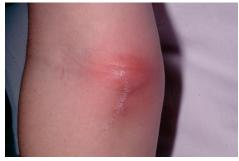

Fig 5. Skin abscess caused by intravenous drug use. There is also early track mark with erythema and crusting inferior to abscess. Image courtesy of Larry Stack, MD.

organisms except in IDUs who skin pop. 57-60 Infections are caused by black tar heroin, which is often cut with dirt that contains the spores. Unlike other microbials, the spores are not destroyed by heating the drug before injection. Actually, the heat stimulates the spores to germinate. Anaerobic bacterial spores injected IV cannot germinate and produce the toxins, but skin and muscle popping leads to an area where the spores can reproduce. 58,59

Other Clostridium species, including novyi, perfingens, sordellii, 61 and histolyticum, 62 have been reported to be the cause of serious illness or death among IDUs. In the spring of 2000, there were 104 cases within 3 months in Europe with a fatality rate of 34%. 62 There were additional cases reported in the United States and Canada. Again, skin/muscle popping was a major risk factor, but the source of the bacteria is still unclear.⁵⁹ An investigation in San Francisco, Calif, isolated Clostridium sordellii from the injection paraphernalia in the home of a case patient.63

Necrotizing fasciitis is also more common among IDUs. Chen et al⁶⁴ reported that 55% of their 107 cases were in IDUs. IDUs with necrotizing fasciitis

most commonly present with pain out of proportion of examination (94%) or hyperthermia/hypothermia (88%). 65 They may not demonstrate the classic findings of hemorrhagic bullae, systemic toxicity, or palpable crepitance. The reports of pain may be mistaken as a drug-seeking behavior, which could be deadly if not taken seriously. Because of this, it is prudent to do surgical exploration in IDUs with cellulitis and unexplained severe pain.⁶⁶

Fungal infections, including dermatophytosis, are commonly seen in IDUs. Disseminated candidiasis was reported among IV heroin users who used lemon juice to dissolve the heroin. The lemon juice contained an overgrowth of yeast. Patients developed high fevers, myalgias, and headaches, with later development of painful scalp nodules that resolved with alopecia. They also had ocular disease (Candida endophthalmitis), pleuritis, and costochondritis. 67-70 Aspergillus and zygomycosis has also been reported among IDUs.⁷¹

In addition to SSTIs, IDUs may develop pseudoaneurysms that may be mistaken for cutaneous abscesses especially when presenting as a nonpulsatile inflammatory mass. Development occurs when drugs are injected accidentally or purposefully into an artery.⁷²

CUTTING AGENTS

Illicit street drugs often contain additional and unexpected substances that are intentionally added or may be unintentional contaminants of the manufacturing process. Diluents (eg, talc, mannitol, dirt, clay) are inert substances added by the dealer to expand the volume of the drug. 32,73 Injection of these substances, especially talc or starch, can form foreign body granulomas. ^{6,74} Adulterants are pharmacologically active additives that enhance the drugs effects. Some examples are quinine, lidocaine, amphetamine, caffeine, heroin, scopolamine, hydroxyzine, laxative, and diphenhydramine. 32,75

Levamisole has recently been discovered to be a common adulterant added to cocaine. Unlike most cutting agents, levamisole is added at the onset of manufacturing in the countries of origin. The US Drug Enforcement Agency reported that 70% of the seized cocaine in 2009 contained levamisole, up from 30% in 2008. 76-78 It is thought that levamisole potentiates the effects of cocaine and increases dopamine levels.⁷⁹ Levamisole is also inexpensive, widely available, and has the right look, taste, and melting point to go unnoticed by cocaine users, which makes it an ideal adulterant.

Levamisole is an antiparasitic medication used for livestock. This medication was used in human beings as treatment for colon cancer, nephritic syndrome,

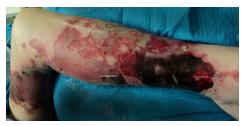

Fig 6. Levamisole-induced purpura in cocaine user. Necrotic and retiform purpura on lower extremity

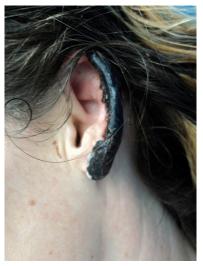

Fig 7. Levamisole-induced purpura of ear in cocaine user.

and rheumatoid arthritis because of its immunomodulating effects, but it was voluntary withdrawn from the US market in 1999 because of neutropenia, agranulocytosis, and vasculitis. 80-82

In 2008, 5 patients with a history of cocaine use were found to have agranulocytosis and fever secondary to levamisole.83 Recently, several additional cases have been reported of agranulocytosis with retiform purpura (Fig 6). 78,84-87 Vasculitis from the levamisole has a distinct presentation with purpuric lesions usually involving the external pinna and cheeks (Fig 7). 88 Biopsy specimen shows leukocytoclastic vasculitis, thrombotic vasculitis, vascular occlusion, or a combination of these. Lupus anticoagulant and/or cytoplasmic or perinuclear antineutrophil cytoplasmic antibodies are usually positive. The lesions typically resolve within 2 to 3 weeks of stopping cocaine and the serologies normalize. Unfortunately, levamisole is difficult to detect because it has a short half-life (5.6 hours) and requires specific testing using gas chromatography or mass spectrometry.⁷⁸ Because of this, the cause is suspected to be a result of levamisole but cannot be proven in many reports within the literature.

CONCLUSION

There are many cutaneous signs of drug abuse. Dermatologists need to recognize these signs to properly diagnose and treat these patients. Because illegal drugs are not regulated, new cutaneous manifestations are always emerging—whether they are from the adulterants that are added or from the drugs themselves. Because of this, dermatologists need to stay up to date with the literature regarding drug abuse and keep drug abuse on their differential diagnoses.

REFERENCES

- Substance Abuse and Mental Health Services Administration. Results from the 2008 national survey on drug use and health: national findings (Office of Applied Studies, national survey on drug use and health series H-36, HHS publication number SMA 09-4434). SAMHSA: Rockville (MD); 2009.
- Sim M, Hulse G, Khong E. Injecting drug use and skin lesions. Aust Fam Physician 2004;33:519-22.
- Darke S, Ross J, Kaye S. Physical injecting sites among injecting drug users in Sydney, Australia. Drug Alcohol Depend 2001;62: 77-82.
- Horowitz HW. Learning to recognize scarring among drug users: a tool for HIV risk reduction. Am J Public Health 1997;87: 1233-4.
- Bergstrom K. Cutaneous clues to drug addictions. J Drugs Dermatol 2008;7:303-6.
- Rosen VJ. Cutaneous manifestations of drug abuse by parenteral injections. Am J Dermatopathol 1985;7:79-83.
- 7. Young AW Jr, Sweeney EW. Cutaneous clues to heroin addiction. Am Fam Physician 1973;7:79-87.
- Del Giudice P, Durant J, Dellamonica P. Hand edema and acrocyanosis: "puffy hand syndrome". Arch Dermatol 2006; 142:1084-5.
- 9. Andresz V, Marcantoni N, Binder F, Velten M, Alt M, Weber JC, et al. Puffy hand syndrome due to drug addiction: a case-control study of the pathogenesis. Addiction 2006;101:1347-51.
- Abeles H. Puffy-hand sign of drug addiction. N Engl J Med 1965;273:1167.
- Neviaser RJ, Butterfield WC, Wieche DR. The puffy hand of drug addiction: a study of the pathogenesis. J Bone Joint Surg Am 1972;54:629-33.
- Cherubin CE, Sapira JD. The medical complications of drug addiction and the medical assessment of the intravenous drug user: 25 years later. Ann Intern Med 1993;119:1017-28.
- US Department of Health and Human Services. Research report series. Cocaine: abuse and addiction. National Institute on Drug Abuse. National Institutes of Health publication number 10-4166, September 2010. Available from: http://www.drugabuse.gov/ sites/default/files/rrcocaine.pdf. Accessed January 31, 2013.
- 14. Office of National Drug Control Policy. The price and purity of illicit drugs: 1981 through the second quarter of 2003 (publication number NCJ 207768), national survey on drug use and health. Washington (DC): Executive Office of the President; 2004.
- Tames SM, Goldenring JM. Madarosis from cocaine use. N Engl J Med 1986;314:1324.
- Feeney CM, Briggs S. Crack hands: a dermatologic effect of smoking crack cocaine. Cutis 1989;44:223-5.
- 17. Anget C, Dabrowski T, Owen C. Cocaine-induced midline destructive lesion. Clin Exp Dermatol 2009;34:469-70.
- Carter EL, Grossman ME. Cocaine-induced centrofacial ulceration. Cutis 2000;65:73-6.

- 19. Schuster DS. Snorters' warts. Arch Dermatol 1987;123:571.
- 20. Hofbauer GF, Hafner J, Trueb RM. Urticarial vasculitis following cocaine use. Br J Dermatol 1999;141:600-1.
- Orriols R, Muñoz X, Ferrer J, Huget P, Morell F. Cocaine-induced Churg-Strauss vasculitis. Eur Respir J 1996;9:175-7.
- 22. Gertner E, Hamlar D. Necrotizing granulomatous vasculitis associated with cocaine use. J Rheumatol 2002;29:1795-7.
- Brewer J, Meves A, Bostwick M, Hamacher K, Pittelkow MR. Cocaine abuse: dermatologic manifestations and therapeutic approaches. J Am Acad Dermatol 2008;59:483-7.
- Marder VJ, Mellinghoff IK. Cocaine and Buerger disease: is there a pathogenetic association? Arch Intern Med 2000;13: 2057-60.
- Bozkurt AK. The role of cocaine in the etiology of Buerger disease is questionable. Arch Intern Med 2001;161:486.
- Friedman D, Wolfsthal S. Cocaine-induced pseudovasculitis. Mayo Clin Proc 2005;80:671-3.
- Lu LK, High WA. Acute generalized exanthematous pustulosis caused by illicit street drugs? Arch Dermatol 2007;143:430-1.
- 28. Hofbauer GF, Burg G, Nestle FO. Cocaine-related Stevens-Johnson syndrome. J Am Acad Dermatol 1994;53:97-8.
- 29. Kerr HD. Cocaine and scleroderma. South Med J 1989;10: 1275-6.
- Attoussi S, Faulkner ML, Oso A, Umoru B. Cocaine-induced scleroderma and scleroderma renal crisis. South Med J 1998; 91:961-3.
- 31. Elpern DJ. Cocaine abuse and delusions of parasitosis. Cutis 1988:42:273-4.
- 32. US Department of Health and Human Services. Research report series: heroin abuse and addiction. National Institute on Drug Abuse. National Institutes of Health publication number 05-4165. May 2005. Available from: http://www.drugabuse. gov/sites/default/files/rrheroin.pdf. Accessed January 31, 2013.
- Bennet RG, Leyden JJ, Decherd JW. The heroin ulcer: new addition to the differential diagnosis of ulcers of the penis. Arch Dermatol 1973;107:121-2.
- 34. Alguire PC. Necrotizing cellulitis of the scrotum: a new complication of heroin addiction. Cutis 1984;43:93-5.
- 35. Downie J, Dicostanzo D, Cohen S. Pemphigus vegetans-Neumann variant associated with intranasal heroin abuse. J Am Acad Dermatol 1998;39:872-5.
- 36. National Institute on Drug Abuse. Research report series: methamphetamine abuse and addiction. National Institutes of Health publication number 06-4210. September 2006. Available from: http://www.drugabuse.gov/sites/default/files/rrmetham.pdf. Accessed January 31, 2013.
- 37. Hamamoto DT, Rhodus NL. Methamphetamine abuse and dentistry. Oral Dis 2009;15:27-37.
- 38. Deloach-Banta LJ. Lichenoid drug eruption: crystal methamphetamine or adulterants? Cutis 1992;50:193-4.
- National Institute on Drug Abuse. Research report series: marijuana abuse. National Institutes of Health publication number 10-3859. September 2010. Available from: http://www.drugabuse.gov/sites/default/files/rrmarijuana.pdf. Accessed January 31, 2013.
- Peyrot I, Garsaud AM, Saint-Cyr I, Quitman O, Sanchez B, Quist
 Cannabis arteritis: a new case report and a review of literature. J Eur Acad Dermatol Venereol 2007;3:388-91.
- 41. Sauvanier M, Constans J, Skopinski S, Barcat D, Berard A, Parrot F, et al. Lower limb occlusive arteriopathy: retrospective analysis of 73 patients with onset before the age of 50 years [in French]. J Mal Vasc 2002;27:69-76.
- 42. Cazalets C, Laurat E, Cador B, Rolland J, Jégo P, Grosbois B. Cannabis arteritis: four new cases [in French]. Rev Med Interne 2003;24:127-30.

- 43. Noël B, Ruf I, Panizzon G. Cannabis arteritis. J Am Acad Dermatol 2008;58(Suppl):S65.
- 44. National Institute on Drug Abuse. Research report series: MDMA (Ecstasy) abuse. National Institutes of Health publication number 06-4728. March 2006. Available from: http://www. drugabuse.gov/sites/default/files/rrmdma_0.pdf. January 31, 2013.
- 45. Wollina U, Kammler HJ, Hesselbarth N, Mock B, Bosseckert H. Ecstasy pimples—a new facial dermatosis. Dermatology 1998;
- 46. Tan B, Foley P. Guttate psoriasis following Ecstasy ingestion. Aust J Derm 2004;45:167-9.
- 47. Orangio GR, Pitlick SD, Della Latta P, Mandel LJ, Marino C, Guarneri JJ, et al. Soft tissue infections in parental drug abusers. Ann Surg 1984;199:97-100.
- 48. Hasan SB, Albu E, Gerst PH. Infectious complications in IV drug abusers. Infect Surg 1988;7:218-32.
- 49. Murphy EL, DeVita D, Liu H, Vittinghoff E, Leung P, Ciccarone DH, et al. Risk factors for skin and soft-tissue abscesses among injection drug users: a case-control study. Clin Infect Dis 2001; 33:35-40.
- 50. Binswanger IA, Kral AH, Bultenthal RN, Rybold DJ, Edlin BR. High prevalence of abscesses and cellulitis among community-recruited injection drug users in San Francisco. Clin Infect Dis 2000;30:579-81.
- 51. Brown PD, Ebright JR. Skin and soft tissue infections in injection drug users. Curr Infect Dis Rep 2002;4:415-9.
- 52. Bergstein JM, Baker EJIV, Aprahamian C, Schein M, Wittman DH. Soft tissue abscesses associated with parenteral drug abuse: presentation, microbiology, and treatment. Am Surg 1995;61:1105-8.
- 53. Webb D, Thadepalli H. Skin and soft tissue polymicrobial infections from intravenous abuse of drugs. West J Med 1979; 130:200-4.
- 54. Swisher LA, Roberts JR, Glynn MJ. Needle licker's osteomyelitis. Am J Emerg Med 1994;12:343-6.
- 55. Olopoenia LA, Mody V, Reynolds M. Eikenella corrodens endocarditis in an intravenous drug user: case report and literature review. J Natl Med Assoc 1994;86:313-5.
- 56. Böhlen L, Mühlemann Dubuis O. Outbreak among drug users caused by a clonal strain of group A streptococcus. Emerg Infect Dis 2000;6:175-9.
- 57. Centers for Disease Control. Tetanus among injecting-drug users—California, 1997. MMWR Morb Mortal Wkly Rep 1998;47:
- 58. Cooper JG, Spilke CE, Denton M, Jamieson S. Clostridium botulinum: an increasing complication of heroin misuse. Eur J Emerg Med 2005;12:251-2.
- 59. Brett MM, Hood J, Brazier JS, Duerden BI, Hahne SJ. Soft tissue infections caused by spore-forming bacteria in injecting drug users in the United Kingdom. Epidemiol Infect 2005;133:575-82.
- 60. Werner SB, Passaro D, McGee J, Schechter R, Vugia DJ. Wound botulism in California, 1951-1998: recent epidemic in heroin injectors. Clin Infect Dis 2000;31:1018-24.
- 61. Kimura AC, Higa JI, Levin RM, Simpson G, Vargas Y, Vugia DJ. Outbreak of necrotizing fasciitis due to Clostridium sordellii among black-tar heroin users. Clin Infect Dis 2004;38:e87-91.
- 62. Williamson N, Archibald C, Van Vliet JS. Unexplained deaths among injection drug users: a case of probable Clostridium myonecrosis. Can Med Assoc J 2001;165:609-11.
- 63. Bangsberg DR, Rosen JI, Aragón T, Campbell A, Weir L, Perdreau-Remington F. Clostridial myonecrosis cluster among injection drug users. Arch Intern Med 2002;162:517-22.
- 64. Chen JL, Fullerton KE, Flynn NM. Necrotizing fasciitis associated with injection drug use. Clin Infect Dis 2001;33:6-15.

- 65. Sudarsky LA, Laschinger JC, Coppa GF, Spencer FC. Improved results from a standardized approach in treating patients with necrotizing fasciitis. Ann Surg 1987;206:661-5.
- 66. Callahan TE, Schecter WP, Horn JK. Necrotizing soft tissue infection masquerading as cutaneous abscess following illicit drug injection. Arch Surg 1998;133:812-8.
- 67. Collignon PJ, Sorrell TC. Disseminated candidiasis: evidence of a distinctive syndrome in heroin abusers. Br Med J 1983;287:
- 68. Bielsa I, Miro JM, Herrero C, Martin E, Latorre X, Mascaro JM. Systemic candidiasis in heroin abusers: cutaneous findings. Int J Dermatol 1987;26:314-9.
- 69. Bisbe J, Miro JM, Latorre X, Moreno A, Mallolas J, Gatell JM, et al. Disseminated candidiasis in addicts who use brown heroin: report of 83 cases and review. Clin Infect Dis 1992;15: 910-23.
- 70. Albini TA, Sun RL, Khurana RN, Roa NA. Lemon juice and Candida endophthalmitis in crack-cocaine misuse. Br J Ophthalmol 2007:91:702-3.
- 71. Leen CL, Brettle RP. Fungal infections in drug users. J Antimicrob Chemother 1992;15:910-23.
- 72. Georgiadis GS, Bessias NC, Pavlidis PM, Pomoni M, Batakis N, Lazarides MK. Infected false aneurysms of the limbs secondary to chronic intravenous drug abuse: analysis of perioperative considerations and operative outcomes. Surg Today 2007;10:
- 73. Redmond WJ. Heroin adulterants and skin disease. Arch Dermatol 1979:115:111.
- 74. Posner DI, Guill MA III. Cutaneous foreign body granulomas associated with intravenous drug abuse. J Am Acad Dermatol 1985:13:869-72.
- 75. Evrard I, Legleye S, Cadet-Taïrou A. Composition, purity and perceived quality of street cocaine in France. Int J Drug Policy 2010:21:399-406.
- 76. Centers for Disease Control and Prevention (CDC). Agranulocytosis associated with cocaine use-four States, March 2008-November 2009. MMWR Morb Mortal Wkly Rep 2009; 58:1381-5.
- 77. US Department of Justice, Drug Enforcement Administration. Cocaine signature program report. January-October 2008. Internal Document.
- 78. Waller JM, Feramisco JD, Alberta-Wszolek L, McCalmont TH, Fox LP. Cocaine-associated retiform purpura and neutropenia: is levamisole the culprit? J Am Acad Dermatol 2010;63: 530-5.
- 79. Chang A, Osterloh J, Thomas J. Levamisole: a dangerous new cocaine adulterant. Clin Pharm Ther 2010;88:408-11.
- 80. Drew SI, Carter BM, Nathanson DS, Terasaki PI. Levamisole-associated neutropenia and autoimmune granulocytotoxins. Ann Rheum Dis 1980;39:59-63.
- 81. Scheinberg MS, Bezerra JB, Almeida FA, Silveira LA. Cutaneous necrotizing vasculitis induced by levamisole. Br Med J 1978;1:
- 82. Rongiotetti F, Ghio L, Ginevri F, Bleidl D, Rinaldi S, Edefonti A, et al. Purpura of the ears: a distinctive vasculopathy with circulating autoantibodies complicating long-term treatment with levamisole in children. Br J Dermatol 1999;140: 948-51.
- 83. Szalavitz M. A common cut in cocaine may prove deadly. Time 2010: Jan 20. Available at: http://www.time.com/time/health/ article/0,8599,1955112,00.html. Accessed January 21, 2013.
- 84. Czuchlewski DR, Brackney M, Ewers C, Manna J, Fekrazad MH, Martinez A, et al. Clinicopathologic features of agranulocytosis in the setting of levamisole-tainted cocaine. Am J Clin Pathol 2010;133:466-72.

- 85. Knowles L, Buxton JA, Skuridina N, Achebe I, Legatt D, Fan S, et al. Levamisole-tainted cocaine causing severe neutropenia in Alberta and British Columbia. Harm Reduct J 2009;6:30.
- 86. Farhat EK, Muirhead TT, Chaffins ML, Douglass MC. Levamisole-induced cutaneous necrosis mimicking coagulopathy. Arch Dermatol 2010;146:1320-1.
- 87. Geller L, Whang TB, Mercer SE, Phelps R. Retiform purpura: a new stigmata of illicit drug use? Dermatol Online J 2011;17:7.
- 88. Bradford M, Rosenberg B, Moreno J. Bilateral necrosis of earlobes and cheeks: another complication of cocaine contaminated with levamisole. Ann Intern Med 2010;152: 758-9.